Figure







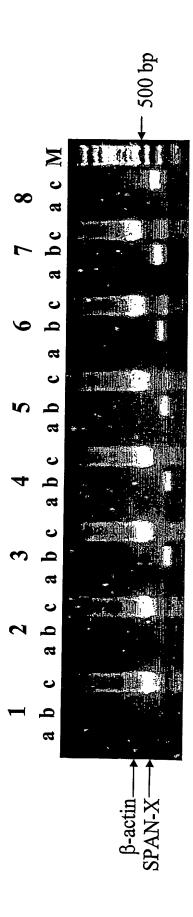

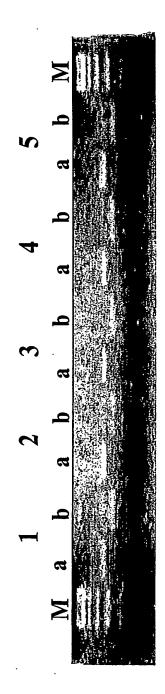

Positive control Negative control Testis Uterus Lischea Thyroid Thymus Spinal cord Skeletal muscle Salivary Prostate Placenta Pancreas Mammary gland gunJ Liver Kidney Heart Fetal liver Cerebellum Brain Adrenal

Figure 5

Figure 4

Figure 5A

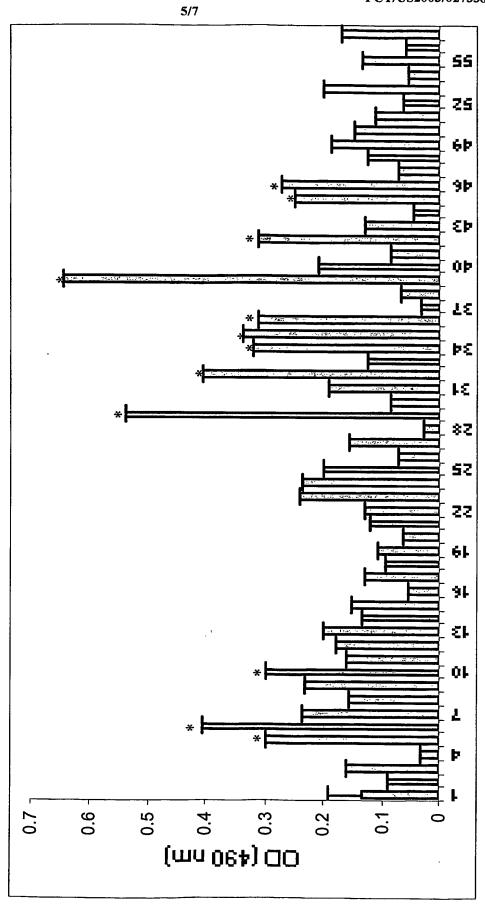

Figure 5B

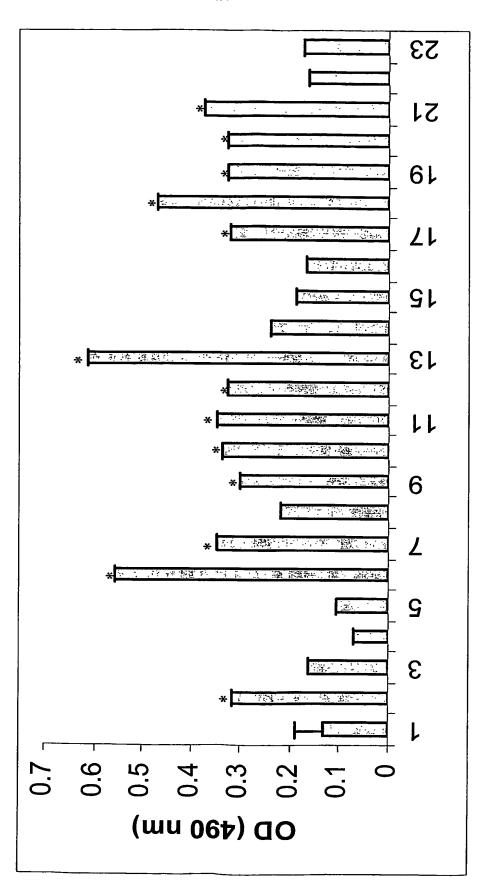

Figure 6

